

## Imatinib mesylate induced erythroderma: A rare case report

Snehal Balvant Lunge<sup>1,\*</sup>, Rohan Bhise<sup>2</sup>

<sup>1</sup>Assistant Professor, Dept. of Dermatology, JNMC, Belgaum, <sup>2</sup>Consulting Oncologist, Dept. of Oncology, KLES Dr. Prabhakar Kore Hospital, Belagavi

**\*Corresponding Author:**

Email: drsnehallunge@gmail.com

### Abstract

Imatinib, a specific tyrosine kinase inhibitor is a newer anticancer agent, which has shown excellent efficacy in managing chronic myeloid leukemia. It is generally well tolerated with few side effects. Most commonly reported adverse events are maculopapular eruptions and periorbital edema. Severe adverse reactions are seen in 5% of patients. Exfoliative dermatitis has been very rarely reported with this drug. We report a case of a 55-year-old female who initially presented with a maculopapular rash and developed erythroderma on continuation of the drug.

**Keywords:** Imatinib mesylate, Adverse cutaneous drug reaction, Erythroderma

### Introduction

Imatinib, a specific tyrosine kinase inhibitor has shown excellent efficacy in management of chronic myeloid leukemia (CML). There may be almost complete remission hematologically in the chronic phase of management of CML due to this drug.<sup>(1)</sup> The drug is mostly well tolerated. However, various dermatologic and also non-dermatologic adverse effects have been reported. Incidence of dermatological adverse effects varies between 9.5% and 69%. Most commonly reported adverse events are maculopapular eruptions, periorbital edema, and the less common ones include Steven Johnson syndrome-Toxic epidermal necrolysis (SJS/TEN), acute generalized exanthematous pustulosis, hypopigmentation, lichenoid reaction, pityriasis rosea, and Sweet's syndrome.<sup>(2)</sup>

### Case Report

A 55-year-old female presented to the oncology outpatient department with complaints of low grade fever and lump on the left side of abdomen since one month duration. Investigations revealed total leukocyte count of 1.2 lakhs/mm<sup>3</sup>. Bone marrow examination revealed 2% blast cells, serum lactate dehydrogenase was 1204 IU/L, and an ultrasound of the abdomen revealed splenomegaly with span of 20cm. Chromosomal studies revealed a bcr- abl gene rearrangement. The case was diagnosed as CML in chronic phase and patient was prescribed imatinib mesylate 400 mg once daily.

Seven days later, she developed redness and scaling involving dorsum of both hands which increased to involve his entire body over a period of 15 days. The lesions were associated with severe itching. There was no history of any other drug intake, or history of fever, jaundice, chest pain, palpitation and dyspnoea on exertion. Imatinib was continued and the rash worsened.

When the patient was referred to us from oncologist, she had generalized skin rash of 21 days duration. General physical examination was unremarkable while systemic examination revealed splenomegaly, 3 cm below costal margin. Cutaneous examination revealed generalized involvement of the body in form of dusky, blanchable erythema, and diffuse fine scaling. At places erythematous plaques present [Fig. 1-3]. Angular cheilitis was present. Ophthalmological examination revealed periorbital edema with conjunctival congestion and loss of eyelashes. Nails showed transverse hyperpigmented bands at the same level in all nails. Investigations revealed hemoglobin of 14.5 gm%, total leukocyte count 11,500/mm<sup>3</sup>, and differential count was polymorphs- 58, lymphocytes- 9, monocytes- 3, and eosinophils 44. Urine examination, blood sugar, renal, and liver function tests were within normal limits.



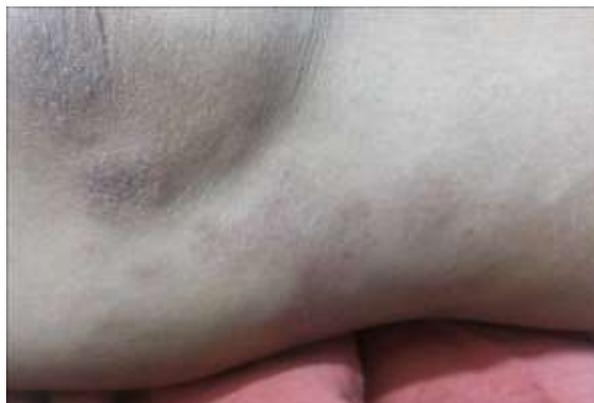

**Fig. 1: Showing multiple erythematous plaque on lower leg**



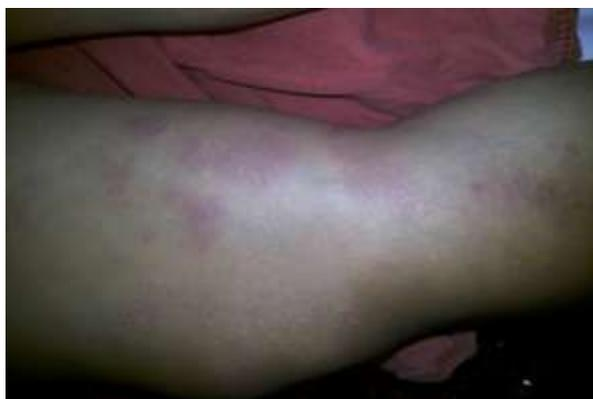

**Fig. 2: Showing multiple erythematous plaque on right leg**



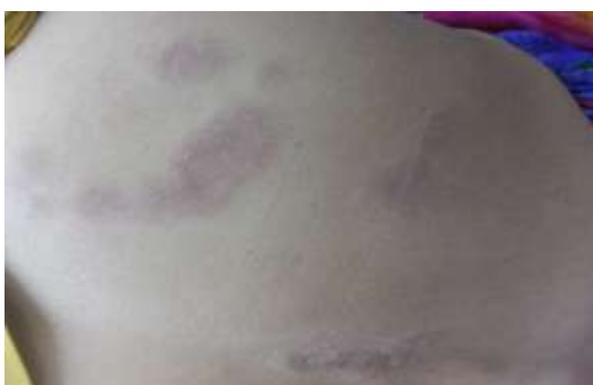

**Fig. 3: Showing multiple erythematous plaque associated with scaling on abdomen**

Imatinib was immediately stopped and patient was prescribed on tablet prednisolone 40 mg/day, which was maintained at full dose for two weeks, tapered by 10 mg every week, and stopped after a total of six weeks. Supportive measures including high protein diet, appropriate temperature control, fluid, and electrolyte balance were provided. Improvement was noted with decreased erythema on 7 day and significant reduction in scaling by day 12. The rash disappeared completely within 4 weeks. Imatinib was discontinued by the oncologist. The patient was changed to an alternative anti-CML medication (Cyclophosphamide based) and rechallenge or desensitization was not done, as erythroderma is considered a severe drug reaction.

### Discussion

Imatinib acts by inhibition of several tyrosine kinase enzymes, including Bcr-Abl tyrosine kinase.<sup>(3)</sup> It is the initial choice of treatment for most patients with CML. Milder skin reactions are more common (30-40%) than the severe ones (2-5%). The drug acts as a dose-dependent inducer of cutaneous adverse reactions with mild reactions to low or intermediate doses (200-600 mg/day), but severe reactions to high dose (600-1000 mg/day). Despite common occurrence of cutaneous adverse event with imatinib, severe adverse

cutaneous drug reactions are uncommon and seen in 5% of cases.<sup>(4,5)</sup> Acute generalized exanthematous pustulosis, epidermal necrolysis, and Steven Johnson syndrome have been reported previously. Other rare reactions mentioned include mycosis fungoides like eruption, follicular mucinosis, porphyria cutanea tarda,<sup>(4)</sup> neutrophilic eccrine hidradenitis, eccrine squamous syringometaplasia, and panniculitis. Repigmentation of gray hair, hyperpigmentation of the nails,<sup>(6)</sup> and skin hypopigmentation have been reported.

There are very few cases of exfoliative dermatitis due to imatinib reported in literature.<sup>(7-9)</sup> Exfoliative dermatitis generally occurs 1-3 wks after starting therapy on initial exposure and within hours to days on rechallenge. Mechanism of development of rash after imatinib administration is not known, however, hypersensitivity reaction as a mechanism has been postulated. In this case causality assessment using Naranjo scale showed that imatinib was the probable cause for the ADRs (Score 7). A similar conclusion was made with WHO-UMC causality categories.

Most of the rashes due to imatinib are self-limiting and do not require discontinuation of treatment. Oral antihistaminics and topical steroids are required in most of these cases. In contrast, severe reactions require discontinuation of drug. Oral desensitization therapy can be used by administering increasing doses of drug in few cases of leukemia for milder reactions.<sup>(10)</sup> For imatinib-intolerant patients, dasatinib and nilotinib are the alternatives.<sup>(11)</sup>

Overall, the incidence of skin rash due to dasatinib and nilotinib is low in comparison with that due to imatinib. The reported incidence of maculopapular rash is  $\leq 34\%$  and  $20\%$  in patients on imatinib and nilotinib or dasatinib, respectively, whereas that of severe skin rash is  $2\%$  with imatinib therapy as compared to  $<1\%$  with dasatinib and nilotinib. The incidence of cross-reactivity between imatinib and other tyrosine kinase inhibitors is very low.<sup>(11)</sup> Thus, we report a rare case of imatinib-induced erythroderma, which required cessation of therapy. Dermatologists should be aware of imatinib as a cause of drug-induced erythroderma.

### References

1. Deininger MW, O'Brien SG, Ford JM, Druker BJ. Practical management of patient with chronic myeloid leukemia receiving Imatinib. *J Clin Oncol.* 21:1637-47.
2. Scheinfeld N. Imatinib mesylate and dermatology part 2: A review of the cutaneous side effects of imatinib mesylate. *J Drugs Dermatol.* 2006;5:228-31.
3. Mathew T, Chandrashekar L, Pulimood S, Srivastava A. Imatinib induced erythroderma. *Australas J Dermatol* 2007;48:193-4.
4. Druker BJ, Lydon NB. Lessons learned from the development of an abl tyrosine kinase inhibitor for chronic myelogenous leukemia. *J Clin Invest* 2000;105:3-7.
5. Pavithran K, Thomas M. Imatinib induced Stevens – Johnson syndrome: Lack of recurrence following

- rechallenge with lower dose. *Indian J Dermatol Venereol Leprol.* 2005;71:1288–9.
6. Prabhash K, Biswas G, Prasad N, Karant N, Sastry PS, Parikh PM. Imatinib-induced nail hyperpigmentation in chronic myeloid leukemia. *Indian J Dermatol Venereol Leprol* 2006;72:63-4.
  7. Banka N, Aljurf M, Hamadah I. Imatinib (STI-571)-induced exfoliative dermatitis in a Saudi patient with deck chair sign. *Dermatology.* 2003;207:329–30.
  8. Mathew T, Chandrashekar L, Pulimood S, Srivastava A. Imatinib induced erythroderma. *Australas J Dermatol.* 2007;48:193–4.
  9. Sanghavi SA, Dongre AM, Khopkar US. Imatinib mesylate induced erythroderma. *Indian J Dermatol Venereol Leprol* 2012;78:408.
  10. Nelson RP Jr, Cornetta K, Ward KE, Ramanuja S, Fausel C, Cripe LD. Desensitization to imatinib in patients with leukemia. *Ann Allergy Asthma Immunol* 2006;97:216-22.
  11. Hartmann JT, Haap M, Kopp HG, Lipp HP. Tyrosine kinase inhibitors - A review on pharmacology, metabolism and side effects. *Curr Drug Metab* 2009;10:470-81.