



Case Report

Anencephalic fetus with craniospinal rachischisis - Case report

Sangeeta S Kotrannavar¹, Vijaykumar S Kotrannavar^{2,*}

¹Dept. of Anatomy, USM- KLE International Medical Programme, Belgaum, India

²Shri JGCHS Ayurvedic Medical College, Ghataprabha, Karnataka, India



ARTICLE INFO

Article history:

Received 04-12-2019

Accepted 22-12-2019

Available online 24-01-2020

Keywords:

Anencephaly

Neural tube defect

Rachischisis

ABSTRACT

Anencephaly is a severe neural tube defect (NTD) caused by failure of closure in the cranial neuropore during fourth week of pregnancy. As a result, major portion of the brain, skull and scalp is absent. Anencephaly may be associated with rachischisis, where defective neural tube closure is extensive and spinal cord is exposed. Overall incidence of anencephaly is one in every 1000 births. It can be easily diagnosed by ultrasonography. Anencephaly newborns are not viable nor treatable and classified as lethal NTDs. Nutritional and environmental factors play a role in production of NTDs. Here we report and discuss a rare case of anencephalic fetus with craniospinal rachischisis of 25 weeks of gestation and their embryological origin.

© 2019 Published by Innovative Publication. This is an open access article under the CC BY-NC-ND license (<https://creativecommons.org/licenses/by/4.0/>)

1. Introduction

Anencephaly is a congenital severe lethal neural tube defect (NTD) occurring one in every 1000 births. It is also most common anomaly affecting the central nervous system (CNS). NTDs involve neural and non-neural tissues like vertebrae, muscles, and skin. NTDs include anencephaly (partial or total absence of brain calvaria), spina bifida, encephalocele (herniation of brain and meninges), craniorachischisis (anencephaly with abnormal vertebrae) and iniencephaly (defect in occipital region with retroflexion of neck and trunk).^{1,2}

Neurulation is a process where neural plate forms neural tube that gives rise to primitive CNS. Neural plate is derivative of neuroectoderm. At the end of third week of pregnancy lateral edges of neural plate elevates and forms neural folds. Later neural folds begin to fuse in the midline, extends cranially and caudally thus forming neural tube. Cranial neuropore closes approximately on 25th day and caudal neuropore on 28th day thus resulting a closed tubular structure of primordial CNS. Cranial part of neural tube

forms brain and caudal part develops into spinal cord. NTDs result from abnormal closure of neural folds in third and fourth week of development.^{1,3}

Anencephaly is caused by failure of closure in the cranial neuropore during fourth week of pregnancy. As a result, major portion of brain is abnormal and development of the calvaria is defective. Most of the nervous tissue is exposed or extruding from skull and undergoes degeneration or atrophy. Generally this condition is referred as anencephaly (without brain), but rudimentary neural tissue is always present, hence for this reason, meroencephaly (partial absence of brain tissue) is a better term. Anencephaly is associated with acrania (absence of calvaria or skullcap) and rarely appears with rachischisis when defective closure is extensive and whole spinal cord is exposed. Rachischisis affects axial structures as a result of faulty induction by notochord or from teratogenic agents. Anencephaly newborns are not viable nor treatable.^{1,3}

2. Case Report

A 24 year old lady with third pregnancy diagnosed with a fetus having anencephaly with craniospinal rachischisis was admitted for medical termination of pregnancy to KLEs

* Corresponding author.

E-mail address: kdrvijaykumar@yahoo.com (V. S. Kotrannavar).

Dr Prabhakar Kore Charitable Hospital &MRC, Belagavi. She belongs to low socioeconomic group, working as a labour in building construction. She had second- degree consanguineous marriage of 4 years. She did not have any habits like tobacco, pan-gutaka, and alcohol.

She was third gravida of 25 weeks and 2 days of gestation as per her last menstrual period (LMP). She had one male child with full term normal delivery of 3 years old, alive, and healthy. History of one abortion at 12 weeks of gestation was noted. Her menstrual cycle was regular with normal flow. No history of pregnancy induced hypertension, gestational diabetes mellitus, diabetes mellitus, cardiac and renal disease. She was taking iron and folic acid (IFA) tablets since beginning of her pregnancy. No family history of NTD occurrence and claimed that she had not used any medication other than IFA.

On examination, she was moderately built, nourished with 150cm in height and 46kg in weight. Her pulse, heart beat and blood pressure was normal. Random blood glucose was 80mg/dl. Urine, HIV and HbSAg tests showed negative result. As per ultrasonography (USG) she had single intrauterine gestation with cephalic presentation of 25 weeks of gestation age as per LMP with estimated fetal weight of 600gms. Fetal anatomy revealed absence of cranial vault, and spinal defect in lumbar region measuring 2.0 x1.7cm and reported as anencephalic fetus with craniospinal rachischisis.

She delivered male macerated stillborn baby of 300 gm by vaginal route. On examination of fetus, scalp and calvaria were absent and brain was exposed with protruded eyes (Figure 1 A). Brain was maldeveloped and replaced by angiomatous mass. Skin was absent over spine exposing whole spinal cord (Figure 1 B). Diagnosed as an anencephalic fetus with craniospinal rachischisis. Umbilical cord was normal showing one vein and two arteries. Genetic study was not carried out.



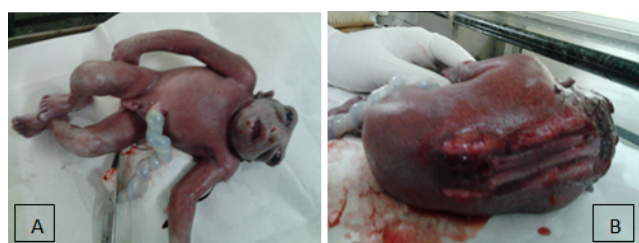

Fig. 1: A & B – showing anencephaly fetus with craniospinal rachischisis

3. Discussion

Prevalence of anencephaly varies from country, race, sex and environmental factors. In a population based study in India frequency of NTDs ranging from 6.57-8.21 per 1000 births, in that anencephaly was reported in 2.5 in 1000

births.⁴ In another prospective study of 3500 consecutive births, in south India 11.4/1000 births of NTDs were found, in that 5.1/1000 births related to anencephaly with craniospinal rachischisis. In previous history of NTDs and in consanguineous marriage cases showed increased risk of having NTDs were more than others.⁵ Highest 11.39/1000 live births incidence of NTDs were found in china⁶ whereas lowest 1/1000 live births incidence was reported in USA.⁷

In developing country, large number of congenital malformation and genetic disorders are one of the causes for infant mortality and morbidity. A study carried on 94640 newborns to know the prevalence of malformations showed 2.03% rate of malformed babies and commonest are NTDs and musculoskeletal disorders.⁸

NTDs are believed to originate from complex interaction of environmental and genetic factors. Environmental factors like age, periconceptual infection, recreational drug use, caffeine, smoking and alcohol influence the genesis of NTDs.^{3,7,8}

Extensive clinical and epidemiological research has demonstrated that poor maternal nutrition mainly folic acid seen in low socioeconomic group increases the risk of NTDs. Other micronutrients like vitamin B6, B12 and minerals like zinc are also important for proper development on neural tube. Certain drugs like, valproic acid, anticonvulsant and exposure to high levels of vitamin A produces NTDs.⁹⁻¹¹ Low maternal vitamin B12 increases the risk of NTDs. Measurement of holotranscobalmin (holo TC) is a sensitive indicator of vitamin B12 status.⁹

Genes involved in folate metabolism are believed to be important in production of NTDs. Gene like Methylene Tetra Hydro Folate Reductase (MTHFR) mutation is responsible for folate related NTDs.^{12,13} Administration of food fortified with folic acid (400 μ g) and synthetic vitamin B12 during periconceptual period has reduced the 50-70% risk of NTDs in USA.^{12,14}

To conclude NTDs are strongly suspected in utero when there is high level of alpha feto protein (AFP) in maternal serum and amniotic fluid. Therefore, in risk pregnancies, measure of AFP level and early USG may help in early identification of NTDs and genetic counseling is beneficial for future planning. Since there are no curative modalities available hence, clinical focus is mainly based on preventive measures. Studies have proven that occurrence of NTDs can be reduced by taking folic acid daily during pregnancy. Since most of the pregnancies are unplanned even an administration of multivitamin containing 400 μ g folic acid should be recommended to all women of child bearing age will diminish the chances of NTDs.

4. Acknowledgement

Authors would like to thank department of OBG, KLEs Dr. Prabhakar Kore Charitable Hospital & MRC, Belagavi for permitting to study the case.

5. Source of Funding

None.

6. Conflict of Interest

None.

References

1. Salder TW. Lagman's Medical Embryology. Lippincott Williams & Wilkins, Philadelphia ; 2012,. p. 63–70 –& 296–297.
2. Gupta H. Neural Tube Defects and Folic Acid Hema Gupta. *Indian Pediatr.* 2004;41:577–586.
3. Moore KL, Persud TVN. The developing human –clinically oriented embryology. Saunders ; 2009,. p. 62–75 –& 348–352.
4. Cherian A, Seenz S, Bullock RK, Antony AC. Incidence of neural tube defects in the least-developed area of India: a population-based study. *Lancet.* 2005;366(9489):930–931.
5. Kulkarni ML, Mathew MA, Reddy V. The range of neural tube defects in southern India. *Arch Dis Childhood.* 1989;64(2):201–204.
6. Li Z, Ren A, Zhang L, Ye R, Li S, et al. Extremely high prevalence of neural tube defects in a 4-county area in Shanxi Province. *China Birth Defects Research Part A: Clinical and Molecular Teratology.* 2006;(4):237–240.
7. Detrait ER, George TM, Etchevers HC, Gilbert JR, Vekemans M, et al. Human neural tube defects: developmental biology, epidemiology, and genetics. *Neurotoxicology Teratology.* 2005;27(3):515–524.
8. Verma IC. Burden of genetic disorders in India. *Indian J Pediatr.* 2000;67(12):893–898.
9. Ray JG, Wyatt PR, Thompson MD, Vermeulen MJ, Meier C, et al. Vitamin B12 and the risk of neural tube defects in a folic-acid-fortified population. *Epidemiol.* 2007;(3):362–366.
10. Blancquaert D, Storozhenko S, Loizeau K, Steur HD, Brouwer D, et al. Folates and folic acid: from fundamental research toward sustainable health. *Crit Rev Plant Sci;*2010(1):14–35.
11. Berry RJ, Li Z, Erickson JD, Li S, Moore CA, et al. Prevention of neural-tube defects with folic acid in China. *Engl J Med.* 1999;(20):1485–1490.
12. der Put V, Nathalie MJ, FonsGabrels, Erik MB, Stevens JA, et al. A second common mutation in the methylenetetrahydrofolate reductase gene: an additional risk factor for neural-tube defects? *Am J Human Genet.* 1998;(5):1044–1051.
13. Martinelli M, Scapoli L, Pezzetti F, Carinci F, Carinci P, et al. C677T variant form at the MTHFR gene and CL/P: a risk factor for mothers? *Am J Med Genet.* 2001;(4):357–360.
14. Houk VN, Oakley GP, Erickson JD, Mulinare J, James LM. Recommendations for the use of folic acid to reduce the number of cases of spina bifida and other neural tube defects. Centers for Disease Control Atlanta, Georgia, USA ; 1992, .

Author biography

Sangeeta S Kotrannavar Assistant Professor

Vijaykumar S Kotrannavar Dean and Professor

Cite this article: Kotrannavar SS, Kotrannavar VS. Anencephalic fetus with craniospinal rachischisis - Case report. *Indian J Anat Surg Head Neck Brain* 2019;5(4):124-126.